Field Number: GW201003D
Examiner(s): M. McCallen

Please use the diagrams below draw any scars, marks, scavenger damage, human interactions, etc.

covered ~~in~~ lesions, raised $\frac{1}{2}$ open.
0.5-1.0 inch in size



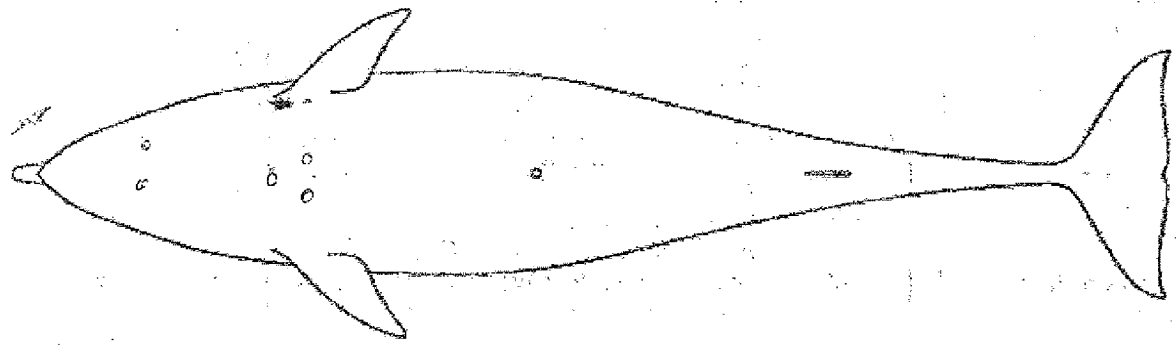

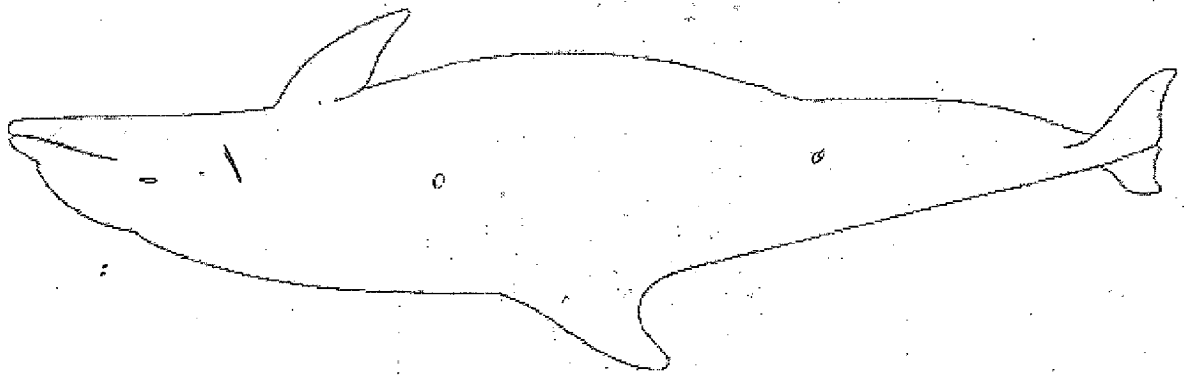

Cetacean Necropsy Report

Animal ID: GW2011003D 30"
Exam Date/Time: 7/29/11
Location: _____
Gender: Female
Weight: _____
Length: cm Girth: cm
Species: T. t.
Age: Adult

Medical History

NONE

Necropsy Observations:

Please note general observations of color, texture, size, shapes, etc of any abnormalities that you noticed. If you did not observe anything unusual write NSF (No Significant Findings). If abnormalities were noted please place a check in the box for samples/photos that were taken. For parasites, give the number or estimated number.

External Exam:

Nutritional state of the animal: Good

Any scars, lesions, discolorations, parasites: Covered in lesions that were raised & some open. Approx 0.5-2 inch in size.

Also had ~~fish~~ staked barnacles on all extremities

- Sampled for Histology
- Frozen
- Parasites
- Photos
- Fungal
- Bacterial

Teeth (note if there are any missing, cracked, or worn): Missing and worn

Muscular/Skeletal System

Blubber: NSF

Muscle: NSF

Diaphragm: NSF

Skeletal (any broken bones, pectoral fin joints): NSF

- Sampled for Histology
- Frozen
- Parasites
- Photos
- Fungal
- Bacterial

Thoracic Cavity

Lungs/Trachea: NSF

length (cm): _____ Width (cm): _____ Height (cm): _____

- Sampled for Histology
- Frozen
- Parasites
- Photos
- Fungal
- Bacterial

Lymph nodes: NSF

- Sampled for Histology
- Frozen
- Parasites
- Photos
- Fungal
- Bacterial

Heart: NSF

Weight (g): _____ LV wall (cm): _____ RV wall (cm): _____

- Sampled for Histology

- Frozen
- Parasites
- Photos
- Fungal
- Bacterial

Esophagus: NSF

Abdominal Cavity

Liver (check bile ducts for parasites): Severely mottled & lumpy
in texture

Weight (g): _____

- Sampled for Histology
- Frozen
- Parasites
- Photos
- Fungal
- Bacterial

Stomach: Collected whole

Weight (g): _____

- Sampled for Histology
- Frozen
- Parasites
- Photos
- Fungal
- Bacterial

Spleen: Abnormally shaped & mottled in color

Weight (g): _____

Pancreas: NSF

Weight (g): _____

- Sampled for Histology
- Frozen

- Parasites
- Photos
- Fungal
- Bacterial

Intestine: NSF

- Sampled for Histology
- Frozen
- Parasites
- Photos
- Fungal
- Bacterial

Colon: NSF

Adrenals: NSF

Weight (g): R. _____ L. _____
 Kidneys: NSF

Right length (cm): _____ Diameter (cm): _____ Weight (g): _____
 Left length (cm): _____ Diameter (cm): _____ Weight (g): _____

- Sampled for Histology
- Frozen
- Parasites
- Photos
- Fungal
- Bacterial

Urinary Bladder: NSF

Reproductive System

Ovaries/Testes: NSF

R. length (cm): _____ Width (cm): _____ Height (cm): _____ Weight (g): _____
 L. length (cm): _____ Width (cm): _____ Height (cm): _____ Weight (g): _____

- Sampled for Histology
- Frozen
- Parasites
- Photos

- Fungal
- Bacterial

Uterus: NSF

Pregnant? (male/female): _____

length (cm): _____

Head

Eyes: NSF

Tongue: NSF

Pharynx/ Larynx: NSF

- Sampled for Histology
- Frozen
- Parasites
- Photos
- Fungal
- Bacterial

Ears: _____

- Sampled for Histology
- Frozen
- Parasites
- Photos
- Fungal
- Bacterial

Brain: partial exam, possible hemorrhage
in Right hemisphere

Weight (g): _____

- Sampled for Histology
- Frozen
- Parasites
- Photos
- Fungal
- Bacterial

Other:

Necropsy Personnel:

Margaret E. McCallister

Preliminary Diagnosis: